The Six Elements of Orofacial Harmony™

The University of the Pacific's Arthur A. Dugoni School of Dentistry's 122nd Alumni Annual Meeting

Frederick West Lectureship

Friday, February 26, 2021

Will A. Andrews, D.D.S.

The *Six Elements of Orofacial Harmony*™ describe the tooth, arch, and jaw characteristics associated with optimum health, function, and appearance. The *Six Elements*™ serve as the treatment goals for the six areas of the orofacial complex for which orthodontists have diagnostic and treatment responsibility:

1) The arch: teeth individually (morphology and positions) and collectively (arch width, depth, shape, length, and symmetry), 2) AP jaw positions, 3) Jaw widths, 4) Jaw heights, 5) Chin prominence and, 6) Occlusion.

Associated with the Six Elements[™] are universal landmarks and referents by which the quality of tooth, arch, and jaw positions can be measured relative to the treatment goals. As a byproduct of treating teeth and jaws the *harmony* of the temporomandibular complex, oral tissues, and external facial tissues are maintained or improved. A patient with *optimal orofacial harmony* may or may not be beautiful but will have optimum health, optimum function, and the best possible appearance.

The Six Elements[™] are also the basis for a three-dimensional and positionally-correct classification system. The qualities of arches and jaws can be clearly and concisely communicated using a numeric and color-coded system.

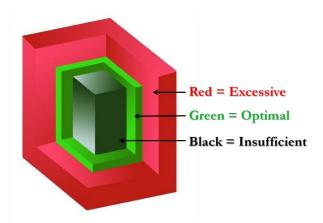

ELEMENT I— Optimal Arch: teeth individually (morphology and positions), teeth collectively (arch width, shape, length, depth, and symmetry) 1-14

An optimal arch is the foundation for the remaining Elements. An arch is optimal when:

- tooth morphology is normal and there is 1 central incisor, 1 lateral incisor, 1 canine, at least 1 premolar, and at least 2 molars per quadrant
- roots are centered faciolingually over basal bone
- roots are surrounded by healthy alveolar bone (maxillary incisor roots in the anterior third of the alveolus)
- crowns are inclined, angulated, and rotated so that their occlusal surfaces can interface and function optimally with teeth in the opposing arch (see *Element VI*)
- the contact areas abut
- the depth of the core line is between 0.0 and 2.5 mm
- the length of the core line equals the sum of the mesiodistal diameters of the teeth in the arch
- the dental midline coincides with the skeletal midline of the jaw
- the skeletal width of the maxilla is in harmony with the skeletal width of the mandible and the shapes of the maxillary and mandibular arches are compatible (see *Element III*)
- there is ample space distal to the terminal molars to allow access for oral hygiene

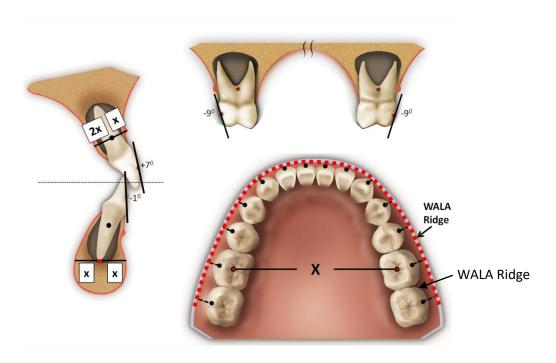

ELEMENT II - Optimal Anterior/Posterior (AP) Jaw Positions 15-23

The AP position of the maxilla is optimal when the Facial Axis points (FA pts.) of *Element I* maxillary incisors are on the Goal Anterior Limit Line (GALL). The best method for assessing this relationship is clinical judgment. The AP position of the mandible is optimal when it is in *centric relation*, the incisors are *Element I* and they interface optimally with *Element I* incisors in an optimal maxilla.

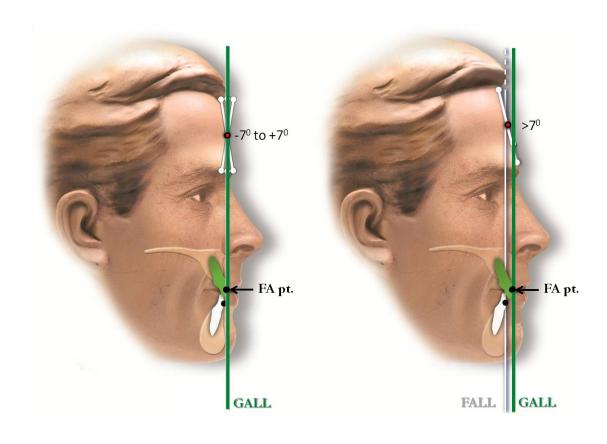

ELEMENT III – Optimal Jaw Widths ^{24,25}

The width of the mandible is naturally optimal for most individuals. The width of the maxilla is optimal when distance X' mm (measured between the mesio-palatal cusp tips of *Element I* maxillary first molars) is equal to distance X mm (measured between the central fossae of *Element I* mandibular first molars).

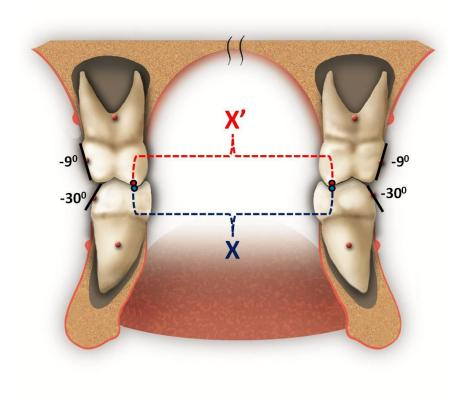

ELEMENT IV – Optimal Jaw Heights ²⁶⁻³⁶

Jaw heights are optimal when:

- the arches are *Element I* and in full occlusion
- the middle anterior, lower anterior, and posterior face heights are in harmony with each other
- the FA pts. of the maxillary incisors are level with the inferior border of the upper lip in repose
- the occlusal plane orientation (inclination and cant) is in harmony with function and esthetics

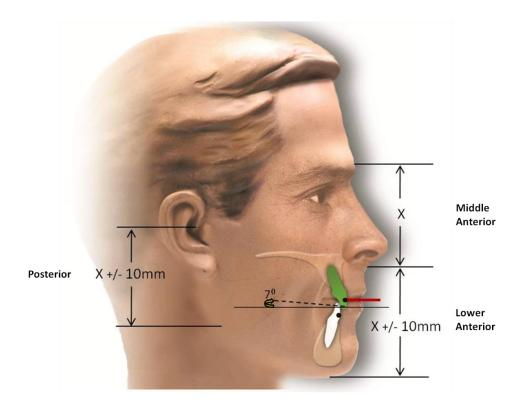

ELEMENT V – Optimal Chin Prominence 37-42

Chin prominence is measured independently of the mandible's AP position. Assuming normal soft tissue thickness, chin prominence is optimal when the AP prominence of pogonion matches the AP prominence of the FA pts. of *Element I* mandibular central incisors.

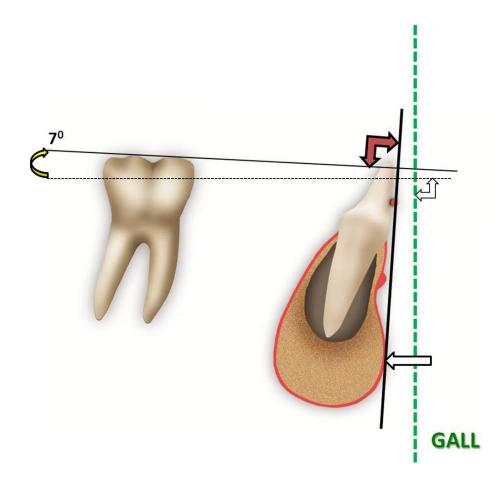

ELEMENT VI – Optimal Occlusion 43-45

The requirements for an optimal occlusion include: *Element I* arches, *Element II*, *III*, and IV jaw characteristics, and the **Six Keys to Optimal Occlusion**©. Collectively, the presence of *Elements I-IV* creates the environment within which an esthetic, functional, and healthy occlusion can exist. The *Six Keys to Optimal Occlusion* are:

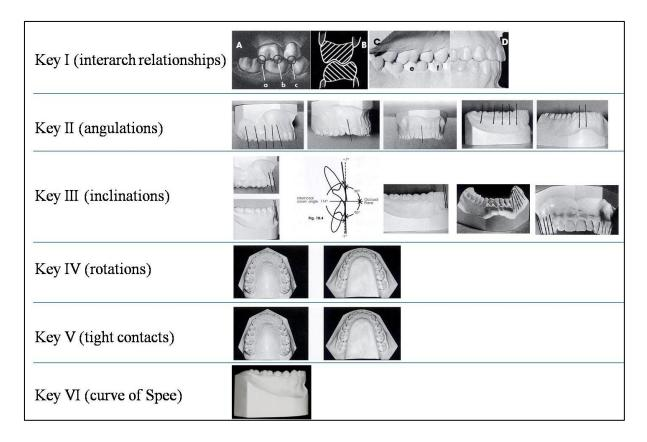

SUMMARY

The **Six Elements of Orofacial Harmony™** are scientifically defensible goals compatible with optimum health, function, and appearance. Differences in size, shape, gender, age, and/or ethnicity between individuals have little influence upon the optimal positions and relationships of the teeth, arches, jaws, and chin when measured relative to the *Six Elements*.

Each Element is diagnosed using landmarks and referents that are tangible, reliable, and universal. They make possible a new three-dimensional and positionally-correct classification system called the *Six**Elements Classification System®™. This system provides the means to accurately communicate a patient's condition relative to the intended post-treatment goals.

DIAGNOSTIC SHEET

Patient Name									Cast #				_ Date				
Forehe	ad Shape	: S F	RAG	G/T_	m	m, G/S ₋	r	nm, FAI	LL/FA pt.		_mm,	U1/Lip)	mm			
MAXILLA									MANDIBLE Face Height								
TEETH					0	С			ОС			Post Ant					
	Core Discrepancy										Г	G					
Element I	AP		x2x2				_,	2 _x2			1						
	SI		_see table				s	_see table			1						
	BL	BL		Left			Left Right					° —	- Sn				
				Right							1						
	BL (j	BL (jaw)) (-)_		
	Internal (D, I		E,strip,open)								- G			4	— (+) <u> </u>		
	ICD										1	_	- Me				
JAWS					0	С	A CONTRACTOR OF THE CONTRACTOR		0	c	•	Core L Depth		Effect o	on Core		
Element II AP							AP				2mm		-1mm	,			
Element III BL											3mm		-2mm	1			
Element IV SI				P A	P A		SI	P A	PA	7	4mm 5mm		-3mm				
Element V							Ро			1	6mm		-7mm	1			
Severity N BN Treatment O C Pre-Treat								atment Width				Pre-Treati	ment Wid	lth			
APPLIANCE PRESCRIPTION									R	V			1				
Maxillary Sets post. ant.							Г	1			Element I Width						
Mandibular Sets post. ant.					Eleme			ent I Width)	00000						
43215	43215	3215	25		325	S	S	S	S	S23	S2	S123	3 S1	234	S1234		
7	6	5	4	+	3	2	1	1	2	3	4	5		6	7		
3215	3215	3215	25	5	325	S	S	S	S	S23	S2	S12	3 51	.23	S123		
TREATM	IENT PLA	N										ii.					
Mo. Strategies							Mo.	Strate	egies								
								Cave	ats								
\Box																	

REFERENCES

Element I

- 1. Andrews LF. Andrews WA. The six elements of orofacial harmony. Andrews J. 2000;1:13-22.
- 2. **Trivino T, Siqueira DF, Andrews WA.** Evaluation of the distances between the mandibular teeth and the WALA Ridge in a Brazilian sample with normal occlusion. AJODO. 2010;137(3):308-309 (online only).
- 3. **Ronay V, Miner RM, Will LA, Arai K.** Mandibular arch form: The relationship between dental and basal anatomy. AJODO. 2008;134(3):430-438.
- 4. **Gupta D, Miner RM, Arai K, Will L.** Comparison of the mandibular dental and basal arch forms in adults and children with Class I and Class II malocclusions. AJODO. 2010;138(1):10-11 (online only).
- 5. **Ball RL, Miner RM, Will L, Arai K**. Comparison of dental and apical base arch forms in Class II Division 1 and Class I malocclusions. AJODO. 2010;138(1):41-50.
- 6. **Conti MF, Vedovello M, Vedovello SAS, Valdrighi HC, Kuramae M**. Longitudinal evaluation of dental arches individualized by the WALA ridge method. Dental Press J Orthod. 2011;16(2):65-74.
- 7. **Weaver KE, Tremont TJ, Ngan P, Fields H, Dischinger T, Martin C, Richards M, Gunel E.** Changes in dental and basal archforms with preformed and customized archwires during orthodontic treatment. Ortho Waves 2012;71:45-50.
- 8. Sangcharearm Y, Ho C. Maxillary incisor angulation and its effect on molar relationships. Angle Orthod. 2007;77(2):221-225.
- Sangcharearm Y, Ho C. Effect of Incisor Angulation on Overjet and Overbite in Class II Camouflage Treatment: A Typodont Study. Angle Orthod. 2007;77(6):1011-1018
- 10. Ghaleb N, Bouserhal J, Bassil-Nassif N. Aesthetic evaluation of profile incisor inclination. Eur J Orthod. 2011 Jun;33(3):228-35.
- 11. **Zou W, Jiang J, Xu T, Wu J**. Relationship between mandibular dental and basal bone arch forms for severe skeletal Class III patients. AJODO 2015;147(1):37-44.
- 12. **Garib DG, Yatabe MS, Ozawa TO, da Silva Filho OG.** Alveolar bone morphology under the perspective of the Computed tomography: Defining the biological limits of tooth movement. Dental Press J Orthod 2010;15(5):192-205.
- Lund H, Grondahl K, Grondahl H-G. Cone beam computed tomography evaluations of marginal alveolar bone before and after orthodontic treatment combined with premolar extractions. Eur J Oral Sci 2012; 120: 201–211.
- 14. Yagci A, Veli I, Uysal T, Ucar FI, Ozer T, Enhos S. Dehiscence and fenestration in skeletal Class I, II and III malocclusions assessed with cone-beam computed tomography. Angle Orthod 2012;82(1):67-74.

Element II

- 15. Andrews LF. Andrews WA. The six elements of orofacial harmony. Andrews J. 2000;1:13-22.
- 16. **Andrews WA.** AP relationship of the maxillary central incisors to the forehead in adult white females. Angle Orthod. 2008;78(4):662-669.
- 17. **Schlosser JB, Preston CB, Lampasso J.** The effects of computer-aided anteroposterior maxillary incisor movement on ratings of facial attractiveness. Am J Orthod Dentofacial Orthop. 2005;127(1):17-24.
- 18. Cao L, Zhang K, Bai D, Tian Y, Guo Y. Effect of maxillary incisor labiolingual inclination and anteroposterior position on smiling profile esthetics. Angle Orthod. 2011;81(1):121-129.
- 19. Adams M, Andrews W, Tremont T, Martin C, Razmus T, Gunel E, Ngan P. Anteroposterior relationship of the maxillary central incisors to the forehead in adult white males. Art and Science of Dentofac Enhancement 2013;14:e2-e9 (online only).
- 20. **Zou B, Zhou Y, Lowe AA, Li H, Pliska B.** Changes in anteroposterior position and inclination of the maxillary incisors after surgical-orthodontic treatment of skeletal class III malocclusions. J Cranio-Maxillo-Facial Surg. 2015;43:1986-1993.

- 21. **Singh V, Sharma P, Kumar P, Bagga D, Sharma R, Kumar P.** Evaluation of Anteroposterior Relationship of Maxillary Central Incisors to a Soft Tissue Plane in Profile Analysis. J Indian Ortho Soc 2014;48(3):180-183.
- 22. Webb MA, Cordray FE, Rossouw PE. Upper-Incisor Position as a Determinant of the Ideal Soft-Tissue Profile. JCO 2016;L(11):661-672
- 23. **Prengsukam N, Saengfai N, Chintavalakorn R, Mitrirattanakul S.** Comparison of Maxillary Central Incisors (MCI) and the Forehead Relationship Between Thai Females with Facial Harmony (FH) and Thai Female Orthodontic Patients: Preliminary Study. E-Poster presented at the AAO Annual Session in Washington, D.C., 2018.
- 24. **Resnick CM, Kim S, Yorlets RR, Calabrese CE, Peacock ZS, Kaban LB.** Evaluation of Andrews' analysis as a predictor of ideal sagittal maxillary positioning in orthograthic surgery. J Oral Maxillofac Surg 2018;76:2169-2176.
- 25. **Gidaly MP, Tremont T, Lin CP, Kau CH, Souccar NM.** Optimal antero-posterior position of the maxillary central incisors and its relationship to the forehead in adult African American females. Angle Orthod 2019:89(1):123-128

Element III

- 26. Andrews LF. Andrews WA. The six elements of orofacial harmony. Andrews J. 2000;1:13-22.
- 27. **Xu H, Han X, Wang Y, Shu R, Jing Y, Andrews WA, Andrews LF, Bai D**. Effect of buccolingual inclinations of maxillary canines and premolars on perceived smile attractiveness. AJODO 2015;147(2):182-189.

Element IV

- 28. Andrews LF. Andrews WA. The six elements of orofacial harmony. Andrews J. 2000;1:13-22.
- 29. Powell H, Humphreys B. Proportions of the aesthetic face. Thieme-Stratton Inc.. New York, NY. 1984.
- 30. **Varlik SK, Demirbas E, Orhan M.** Influence of lower face height changes on frontal facial attractiveness and perception of treatment need by lay people. Angle Orthod. 2010;80(6):1159-1164.
- 31. **Geron S, Wasserstein A.** Influence of sex on the perception of oral and smile esthetics with different gingival display and incisal plane inclination. Angle Orthod. 2005;75(5):778-784.
- 32. Hulsey CM. An esthetic evaluation of lip-teeth relationships present in the smile. Am J Orthod. 1970;57(2):132-144.
- 33. Batwa W, Hunt NP, Petrie A, Gill D. Effect of occlusal plane on smile attractiveness. Angle Orthod. 2012;82(2):218-223.
- 34. **Sarver DM.** The importance of incisor positioning in the esthetic smile: The smile arc. Am J Orthod Dentofacial Orthop. 2001;120:98-111
- 35. **Farkas LG, Katic MJ, Hreczko TA, Deutsch C, Munro IR.** Anthropometric proportions in the upper lip-lower lip-chin area of the lower face in young white adults. Am J Orthod. 1984;86(1):52-60.
- 36. **Ioi H, Yasutomi H, Nakata S, Nakasima A, Counts AL**. Effect of lower facial vertical proportion on facial attractiveness in Japanese. Orthodontic Waves 2006;65(4):161-165.
- 37. **Naini FB, Donaldson ANA, McDonald F, Cobourne MT.** Influence of chin height on perceived attractiveness in the orthognathic patient, layperson, and clinician. Angle Orthod. 2012;82(1):88-95.
- 38. Knight H, Keith O. Ranking facial attractiveness. Eur J Orthod. 2005;27:340-348.

Element V

- 39. Andrews LF. Andrews WA. The six elements of orofacial harmony. Andrews J. 2000;1:13-22.
- 40. Holdaway RA. A soft tissue cephalometric analysis and its use in orthodontic treatment planning. Part I. Am J Orthod 1983;84:1-28
- 41. **Holdaway RA.** A soft tissue cephalometric analysis and its use in orthodontic treatment planning. Part II. Am J Orthod 1984;85:279-93
- 42. **Arnett GW, Jelic JS, Kim J, Cummings DR, Beress A, Worley CM, Chung B, Bergman R.** Soft tissue cephalometric analysis: Diagnosis and treatment planning of dentofacial deformity. Am J Orthod Dentofacial Orthop 1999;116(3):239-253.
- 43. **Arnett GW, Bergman RT.** Facial Keys to orthodontic diagnosis and treatment planning. Part I. Am J Orthod Dentofacial Orthop 1993;103:299-312.

44. **Arnett GW, Bergman RT.** Facial Keys to orthodontic diagnosis and treatment planning. Part II. Am J Orthod Dentofacial Orthop 1993;103:395-411.

Element VI

- 45. Andrews LF. Andrews WA. The six elements of orofacial harmony. Andrews J. 2000;1:13-22.
- 46. Andrews LF. The Six Keys to Normal (Optimal) Occlusion. AJO. 1972;62:296-309.
- 47. Andrews LF. Straight-Wire-The Concept and Appliance. San Diego, CA. L.A. Wells Co., 1989

Growth and Growth Modification

- 48. Coben SE. Basion Horizontal Coordinate Tracing Film. JCO 1979;13(9):598-605.
- 49. **Broadbent BH Sr., Broadbent BH Jr., Golden WH**. Bolton Standards of Dentofacial Developmental Growth. C.V. Mosby, St. Louis, Missouri, 1975.
- 50. **Thiruvenkatachari B, Harrison JE, Worthington HV, O'Brien KD**. Orthodontic treatment for prominent upper front teeth (Class II malocclusion) in children (Review). The Cochrane Library 2013, Issue 11.
- 51. **Bjork A.** The use of metallic implants in the study of facial growth in children; method and application. Am J Phys Anthrop 1968;29:243-254.
- 52. **Siara-Olds NJ, Pangrazio-Kulbersh V, Berger J, Bayirli B.** Long-term dentoskeletal changes with the bionator, herbst, twin-block, and MARA functional appliances. Angle Orthod. 2010;80(1):18-29.
- 53. O'Brien K, Wright J, Conboy F, Sanjie Y, Mandall N, Chadwick S, Connolly I, Cook P, Birnie D, Hammond M, Harradine N, Lewis D, McDade C, Mitchell L, Murray A, O'Neill J, Read M, Robinson S, Roberts-Harry D, Sandler J, Shaw I. Effectiveness of early orthodontic treatment with the twin-block appliance: A multicenter, randomized, controlled trial. Part 1:Dental and skeletal effects. Am J Orthod Dentofacial Orthop. 2003;124(3):234-243.
- 54. **Livieratos FA, Johnston LE**. A comparison of one-stage and two-stage nonextraction alternatives in matched Class II samples. Am J Orthod Dentofacial Orthop. 1995;108(2):118-131.

Cephalometrics

- 55. **Oh HS, Korn EL, Zhang X, Liu Y, Xu T, Boyd R, Baumrind S.** Correlations between cephalometric and photographic measurements of facial attractiveness in Chinese and US patients after orthodontic treatment. Am J Orthod Dentofacial Orthop. 2009;136:762.e1-762.e14.
- 56. **Devereux L, Moles D, Cunningham SJ, McKnight M.** How important are lateral cephalometric radiographs in orthodontic treatment planning? Am J Orthod Dentofacial Orthop. 2011;139(2):e175-e181.
- 57. **Kiekens RMA, Kuijpers-Jagtman AM, van 't Hof MA, van 't Hof HS, Maltha JC.** Facial esthetics in adolescents and its relationship to "ideal" ratios and angles. Am J Orthod Dentofacial Orthop. 2008;133:188.e1-188.e8.
- 58. **Contardo L, Ceschi M, Denotti G, Di Lenarda R.** Differences in skeletal Class II diagnosis using various cephalometric analyses. JCO 2008;42(7):389-392.